

Auckland Animal Eye Centre

Ophthalmic Examination Certificate



Patient No: 11389

Date of Examination: 03/08/2015

Owner: Alison Battick

Address: 150 Braddick Road

R.D.5 Wellsford

Breed: Labrador Rtrvr

Age / DOB: 27/04/2014

Patient: Eric

K.C.Name: Jancerie Turmeric

K.C.No: 03583-2014

Chip: 900 008800620375

Sex: male

Colour: Yellow

I/we hereby declare that the dog submitted for examination is the dog described.

Previous Examination: Affected: ☐ Not Affected: ☐ Unknown: ☐ Not Examined: ☒

Examination Techniques: Indirect Ophthalmoscopy: X, Biomicroscopy: X, Mydriatic: X, Other: ☐

Regions:	Eyelids	Cornea	Lens	Fundi	Other
Not Affected	☒	☒	☒	☒ ①	☒
Undetermined	☐	☐	☐	☐	☐
Affected	☐	☐	☐	☐	☐

Comments:

① ⑤ multiple focal retinal
scars - poor vision??
Not graded

R

L



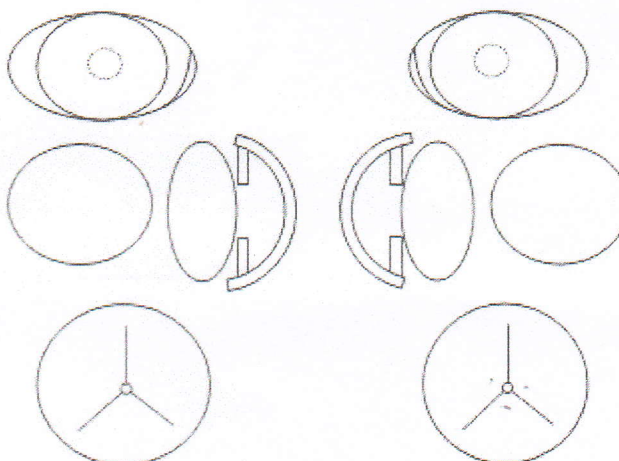

**Annual Re-examination
Recommended**

Signed:
P. N. Collinson
BVSc, MVS, FACVSc

18 Barrack Road, Mt Wellington, Auckland 1060, New Zealand
Ph (09) 5277697, Fax (09) 5277690, Email: eyevet@xtra.co.nz

SEK

900 008800620375

14/02/17. Bilateral facial retinal scars R+L
+ broad facial areas of subtle
retinal thinning

- Caution with biopsy at this
time RLC 6 months



30/05/17 - As above, bilateral retinal scars (L) peripheral
(R) more peripheral & associated retinal thinning.
Do not appear to have progressed in 3-4
months chance of genetic / inherited



RV 6 months