

Auckland Animal Eye Centre

Ophthalmic Examination Certificate



Patient No: 9998

Date of Examination: 25/03/2014

Owner: Ross & Jill Brooker

Address: 837 Hauraki Road

R.D.4 Thames

Breed: Basset Hound

Age / DOB: 27/02/2009

Patient: Barney

K.C.Name: Bayparque Penateka

K.C.No: 03755-2009

Chip: 900 100000128497

Sex: male

Colour: Tri Colour

I/we hereby declare that the dog submitted for examination is the dog described.

Previous Examination: Affected: ___ Not Affected: ___ Unknown: ___ Not Examined: ___

Examination Techniques: Indirect Ophthalmoscopy: X, Biomicroscopy: X, Mydriatic: X, Other: Gonio

Regions:	Eyelids	Cornea	Lens	Fundi	Other
Not Affected	___	___	___	___	___
Undetermined	___	___	___	___	___
Affected	___	___	___	___	___

Comments:

① Bilateral poor eyelid competence R

L

② Bilateral dry eye (L) > (R)
with marked corneal
scarring

③ Bilateral retinopathy -
difficult to visualize



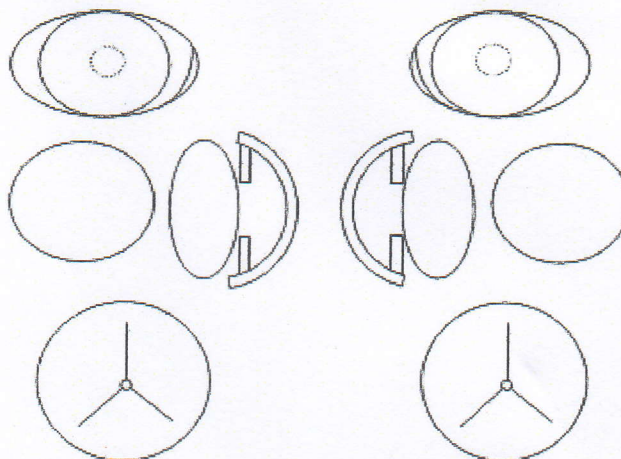

Annual Re-examination
Recommended

Signed: P. N. Collinson
P. N. Collinson
BVSc, MVS, FRCVSc

22/08/14

choice ④ corneal ulceration is marked granulation tissue
associated with epithelial ulceration + KCS