

Ophthalmic Re-Examination Certificate

Owner: D Roberts

Name: Jazz

Date: 04/04/18

Previous deposits falling non-treated 6000 - non
essentially normal in ② - some still in ①
Not significant - OK to breed

Right eye	Left eye	Cornea	Conjunctiva	Iris	Pupil	Other
✓	✓	✓	✓	✓	✓	✓



① Right eye - 1 cataract, 1 glaucoma
② Left eye - 1 cataract, 1 glaucoma
③ Right eye - 1 cataract, 1 glaucoma
④ Left eye - 1 cataract, 1 glaucoma

Recommend 1 EIV 3-6 mW


24/04/18
24/04/18

Auckland Animal Eye Centre

Ophthalmic Examination Certificate



Patient No: 10844

Date of Examination: 27/01/2015

Owner: Denise Roberts

Address: 576 Woodcock Road

R.D.1 Warkworth

Breed: Labrador Rtrvr

Age / DOB: 9/08/2014

Patient: Jazz

K.C. Name: Ashdale Mid-Knight Jazz

K.C. No: 05909-2014

Chip: 900 108001654198

Sex: female

Colour: Black

I/we hereby declare that the dog submitted for examination is the dog described.

Previous Examination: Affected: ___ Not Affected: ___ Unknown: ___ Not Examined: ☒

Examination Techniques: Indirect Ophthalmoscopy: X, Biomicroscopy: X, Mydriatic: X, Other: ___

Regions:	Eyelids	Cornea	Lens	Fundi	Other
Not Affected	☒	☒	☒	☒	☒
Undetermined	☐	☐	☐	☐	☐
Affected	☐	☐	☐	☐	☐

Comments:

- ① Bilateral unusual deposits following both horizontal retinal blood vessels
- likely myxoid & not significant
- Recurrent RIV 3-6 weeks

10/12/2015

No change - essentially Normal

26/01/2017

Essentially Normal

R

L



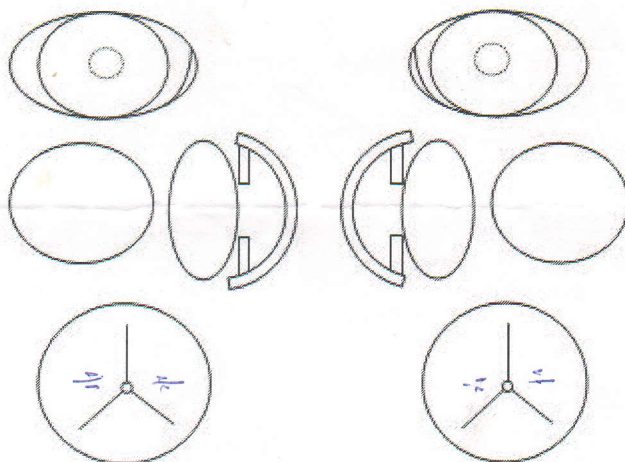

Annual Re-examination Recommended

Signed:

P. N. Collinson

BVSc, MVS, FRCVSc

18 Barrack Road, Mt Wellington, Auckland 1060, New Zealand

Ph (09) 5277697, Fax (09) 5277690, Email: eyevet@xtra.co.nz