



Ophthalmic Examination Certificate

Patient No: 7246

Date of Examination: 28/03/2011

Owner: Alison Battick

Address: 150 Braddick Road

R.D.5 Wellsford

Breed: Labrador Rtrvr

Age / DOB: 2/08/2010

Patient: Amber

K.C.Name: Jancerie Butterbean

K.C.No: 06473-2010

Chip: 900 088000147785

Sex: female

Colour: Yellow

I/we hereby declare that the dog submitted for examination is the dog described.

Previous Examination: Affected: ___ Not Affected: ___ Unknown: ___ Not Examined: ☒

Examination Techniques: Indirect Ophthalmoscopy: X, Biomicroscopy: X, Mydriatic: X, Other: ___

Regions:	Eyelids	Cornea	Lens	Fundi	Other
Not Affected	☒	☒	☒	☒	☒
Undetermined	☐	☐	☐	☐	☐
Affected	☐	☐	☐	☐	☐

Comments:

Small spot of pigment locally on (R) lat tarsal fundus
- not significant.

R

L



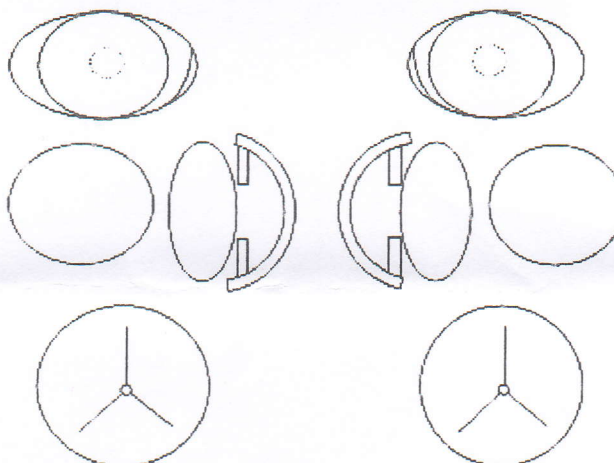

Annual Re-examination Recommended

Signed:
P. N. Collinson
BVSc, MVS, FACVSc

18 Barrack Road, Mt Wellington, Auckland 1060, New Zealand
Ph (09) 5277697. Fax (09) 5277690. Email: evevet@xtra.co.nz



Ophthalmic Re-Examination Certificate

Owner: A. Baltrick

Name: Amber

Date: 10/02/12

No change to certificate - Normal

05/08/13 - Prominent posterior 4 sutures in
Bilateral Not significant

Regions	Not Affected	Affected
Cornea	☒	☐
Iris	☒	☐
Pupil	☒	☐
Other	☒	☐



Signed:
P. N. Callinan
BVSc MSc FRCVS

Auckland Animal Eye Centre

900088000147785

Ophthalmic Examination Certificate



Patient No: _____

Date of Examination: 15/08/2014

Owner: Alison Battrick

Address: 150 Braddick Road

R.D.5 Wellsford

Breed: Labrador

Age / DOB: 02/08/2010

Patient: Amber / ButterbearK.C. Name: Jancerie ButterbearK.C. No: 06473-2010Chip: chip didn't scanSex: F Colour: Yellow

I/we hereby declare that the dog submitted
for examination is the dog described.

Previous Examination: Affected: ___ Not Affected: ___ Unknown: ___ Not Examined: ___

Examination Techniques: Indirect Ophthalmoscopy: X, Biomicroscopy: X, Mydriatic: X
Other: _____

Regions:	Eyelids	Cornea	Lens	Fundi	Other
Not Affected	☒	☒	☒	☒	☒
Undetermined	☐	☐	☐	☐	☐
Affected	☐	☐	☐	☐	☐

Comments

Mild bilateral Asteria lens
Suture lines - Not significant

R

L



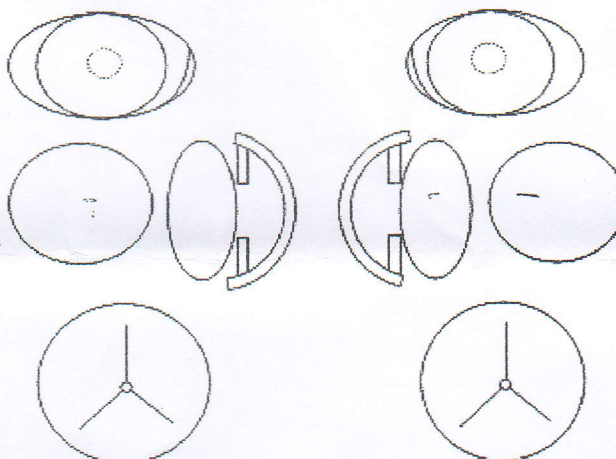

Annual Re-examination
Recommended

Signed: P. N. Collinson
BVSc, MVS, FRCVSc

18 Barrack Road, Mt Wellington, Auckland 1060, New Zealand
Ph (09) 5277697, Fax (09) 5277690, Email: eyevet@xtra.co.nz