

Breed : Swedish Vallhund
Microchip : 982000148412072
Registration : 07196-2010
Owner : Barahwolfe Peta Dowle



Case ID : 23730
Lab ID : DOG44137
Date Printed : 03-Jul-14

Canine Profile Report

Barahwolfe Lemon Cheesecake (Pippy) - DOG44137

The following DNA profile is a unique representation of the genetic identification of DOG44137											
PEZ01	FHC2054	FHC2010	PEZ05	PEZZ0	PEZ12	PEZ03	PEZ06	PEZ08	FHC2079	PEZ16	
119	160	233	107	181	283	142	188	231	279	296	
123	160	233	107	185	305	142	190	234	279	308	

Certified Result

Results reviewed and confirmed by :
Animal Network

Please visit our website for further details on this DNA test.

www.animalnetwork.com.au



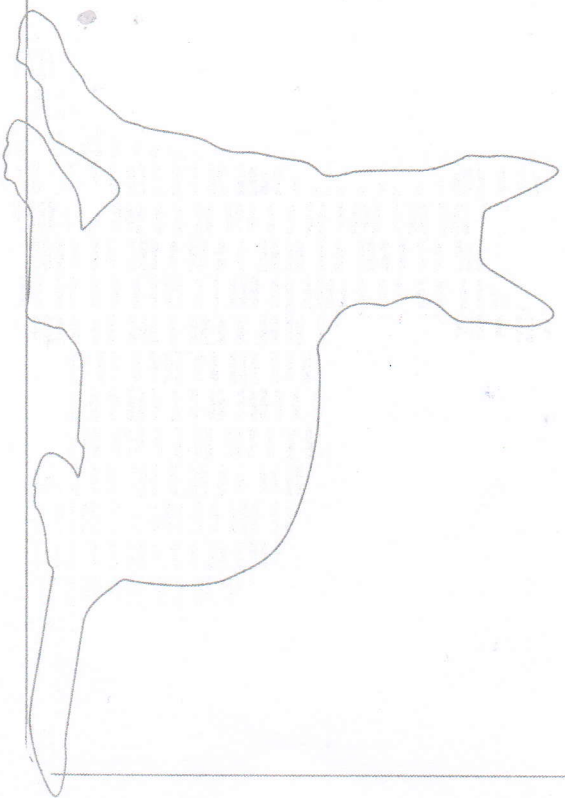

LAVELLE'S DIAGNOSTIC IMAGING

RB LAVELLE MA Vet MB MRCVS DVR FANZCVS FAVA

ABN755 75202799

Canine Hip & Elbow Dysplasia Evaluation Report

KC Name:	Barahwolfe Lemon Cheesecake	Identification No:	982000148412072
KC Reg No:	07196-2010	Pet Name:	

Date Radiograph taken:	05.12.2013	Breed:	Swedish Vallhund
Sex:	Female	DOB:	08.08.2010
Name of Owner:	Mrs Peta Dowle	Address:	862 Lawrence-Waitahuna Highway RD3 Lawrence 9593
		Email:	petadowle@yahoo.com tomhendersonnz@gmail.com

Pedigree details must be included

Sire:	Candace Valkrista Voyager	PGS	Westorps Road Runner At Candace
		PGD	Svedala Tuva Tusenfoting At Candace
Dam:	Valkrista Silver Possum	MGS	Leesway Man About Town
		MGD	Valkrista Popinjay

The results of the examination will be used at a future date for the purposes of statistical research which will be published. Please check that the particulars above are correct and relate to the dog submitted for radiographic examination by: Lawrence Vet Services.

Signature of owner: _____

Please inform Dr R B Lavelle, 80 Ashworths Road, Lancefield, Victoria, 3435 if you object to the use of the results. Telephone (03) 5429 1682 BH

Film quality: Satisfactory

Positioning: Pelvis tilted L side down

HIP JOINT	RIGHT	LEFT	COMMENT
Norberg angle	0	0	
Subluxation	1	3	
Cranial acetabular edge	1	2	
Dorsal acetabular edge	0	0	
Cranial effective acetabular rim	0	0	
Acetabular fossa	0	0	
Caudal acetabular edge	0	0	
Femoral head/neck exostosis	0	0	
Femoral head recontouring	0	0	
TOTAL	2	5	Total Score: 7 (maximum score 106) Breed average cumulative: 9.00 Post 2000: 6.00

Comment: Australian averages. No ID on radiograph

Elbow Grade: Right:		Left:	
Date received for examination:	20.12.2013	  RB LAVELLE MA Vet MB MRCVS DVR FANZCVSc FAVA	
Date returned:	20.12.2013		