

Auckland Animal Eye Centre

Ophthalmic Examination Certificate



Patient No: 6327

Date of Examination: 29/03/2010

Owner: Alison Battick
Address: 150 Braddick Road
R.D.5 Wellsford
Breed: Labrador
Age / DOB: 1/12/2008

Patient: Sunny
K.C. Name: Jancerie Mellow Yellow (Imp UK)
K.C. No: KCJ16807
Chip: E978101080005153 *e*
Sex: male **Colour:** Yellow

I/we hereby declare that the dog submitted for examination is the dog described.

Previous Examination: Affected: ☐ Not Affected: ☐ Unknown: ☒ Not Examined: ☐

Examination Techniques: Indirect Ophthalmoscopy: X, Biomicroscopy: X, Mydriatic: X,
Other: _____

Regions:	Eyelids	Cornea	Lens	Fundi	Other
Not Affected	☒	☒	☒	☒	☒
Undetermined	☐	☐	☐	☐	☐
Affected	☐	☐	☐	☐	☐

Comments:

R

L



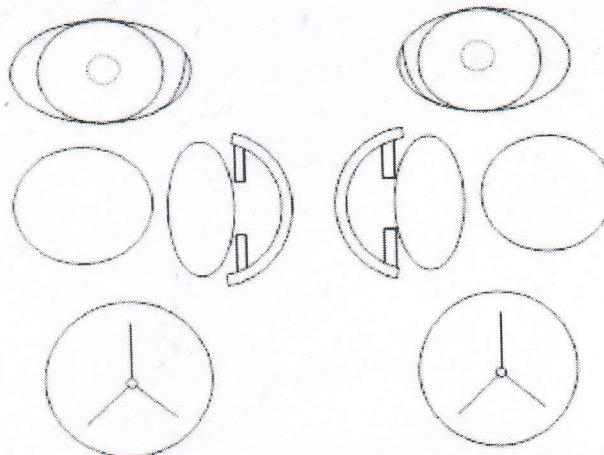

**Annual Re-examination
Recommended**

Signed: *P. N. Collinson*
P. N. Collinson
BVSc, MVS, FACVSc

18 Barrack Road, Mt Wellington, Auckland 1060, New Zealand
Ph (09) 5277697. Fax (09) 5277690. Email: evevet@xtra.co.nz

Revised Summary - chip &

Jancerie Mellow Yellow

28/03/11 - Normal Can

12/04/12 Normal Can

15/04/13 - Left minor particulate nuclear opacities
(minimal significance) otherwise

Normal Can

15/08/2014 978 101080005153 Can

Bilateral significant multi-lobed
inflammatory retinopathy
Treat for 4 wks & re-eval.
- Not Genetic Can

03/08/15

chip OK - as above

Retinopathy present but not active

Not Genetic Can

09/08/16

chip OK ✓

Retinopathy as above - no change

Bilateral minor nuclear cataracts
now class 1 ⊕ - Possible.

Not Genetic w/ his breed. Can

08/09/17

chip OK

Retinopathy as above - no change

Lens changes as above - no progression.

⊕ small iris/ciliary body cyst

Not Genetic Can